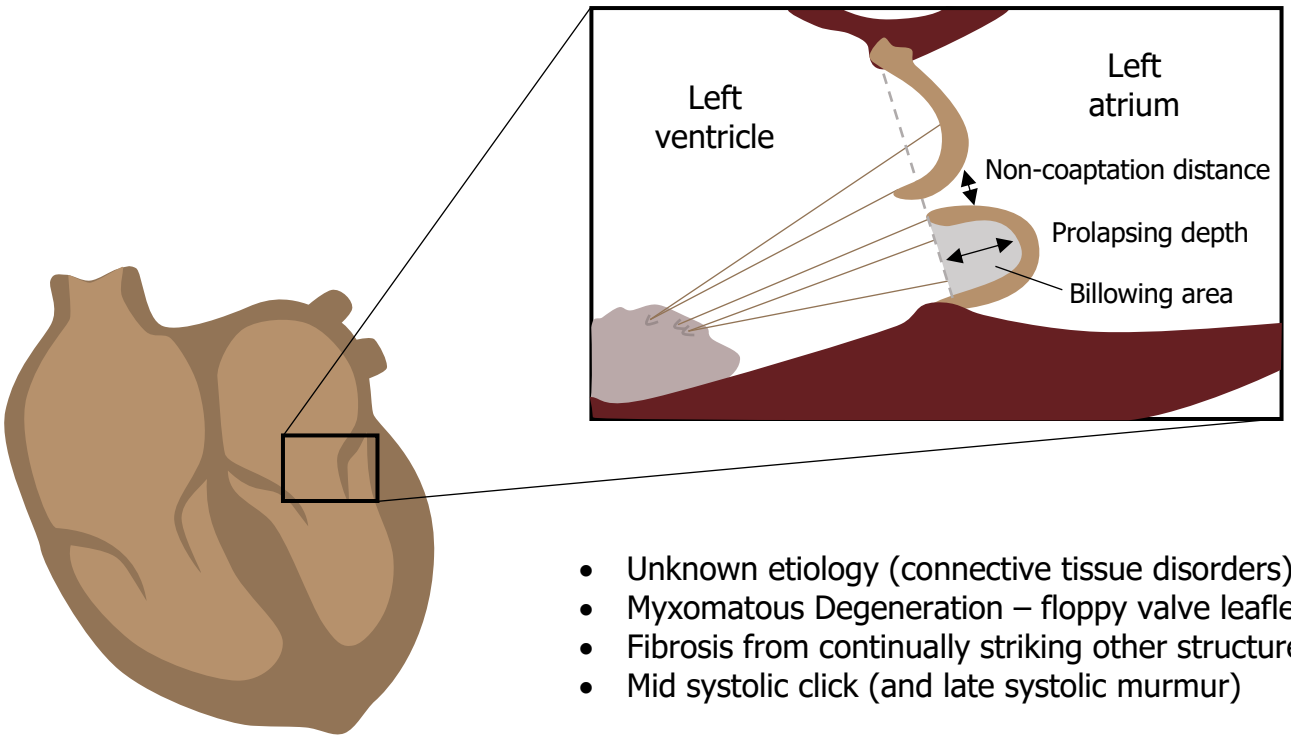

- Unknown etiology (connective tissue disorders)
- Myxomatous Degeneration – floppy valve leaflet
- Fibrosis from continually striking other structures
- Mid systolic click (and late systolic murmur)